DIFERENCIAL HIPERINTENSIDADE DE SINAL SUBCORTICAL DOS GIROS PRÉ CENTRAIS



Linha hiperintensa em T2/FLAIR e difusão



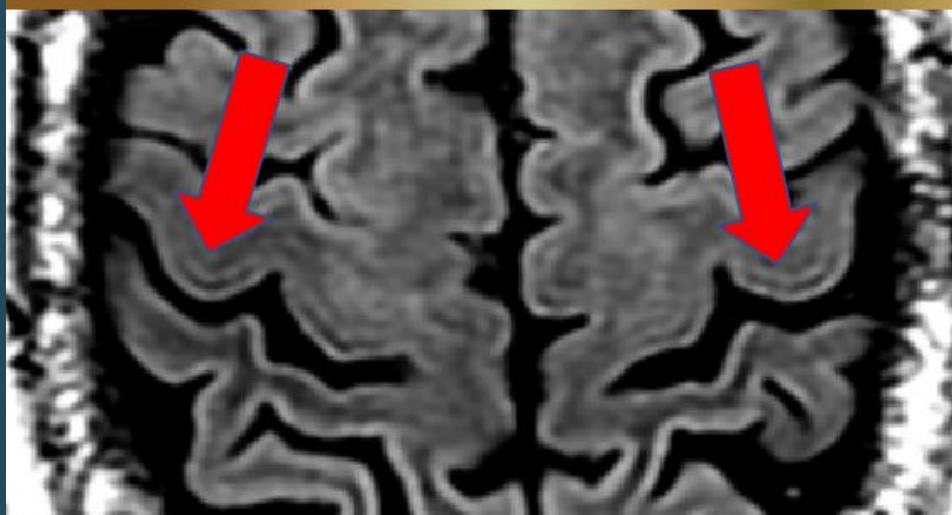

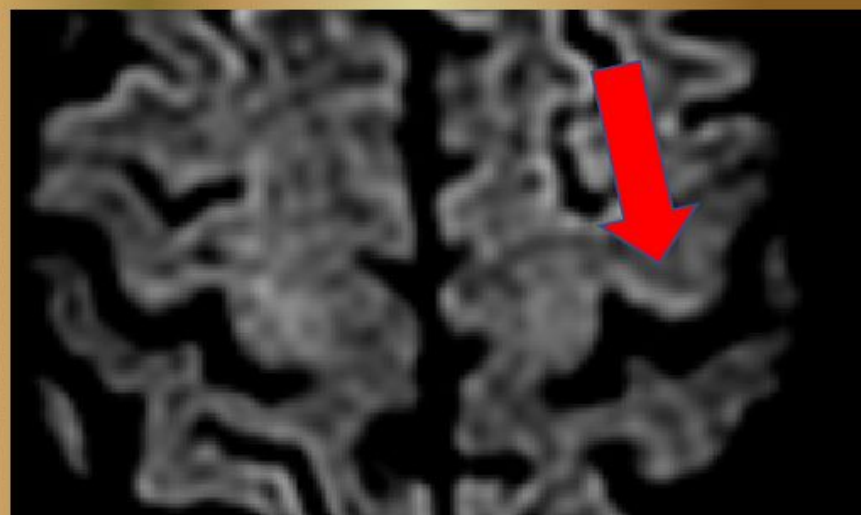

Linha hiperintensa em T2/FLAIR e difusão



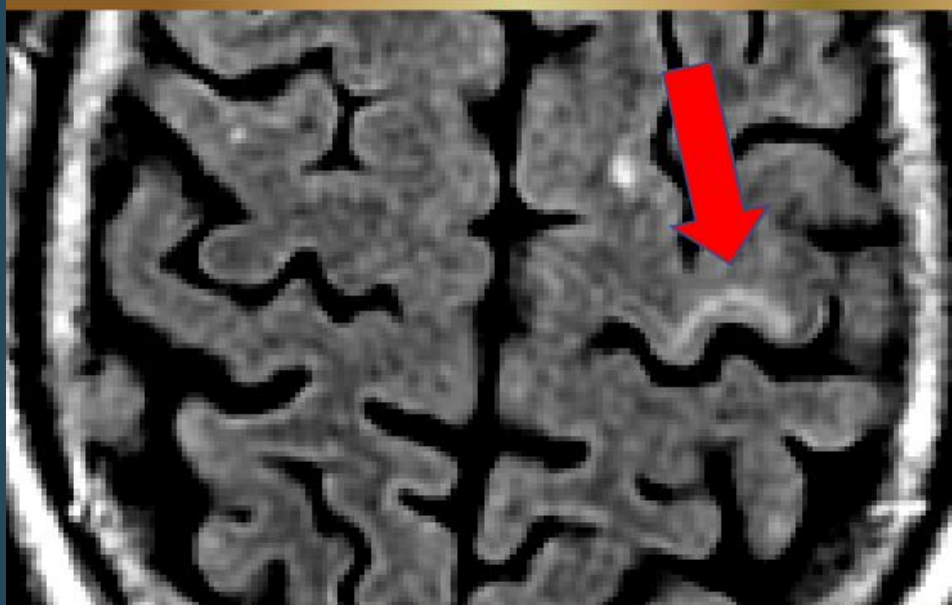

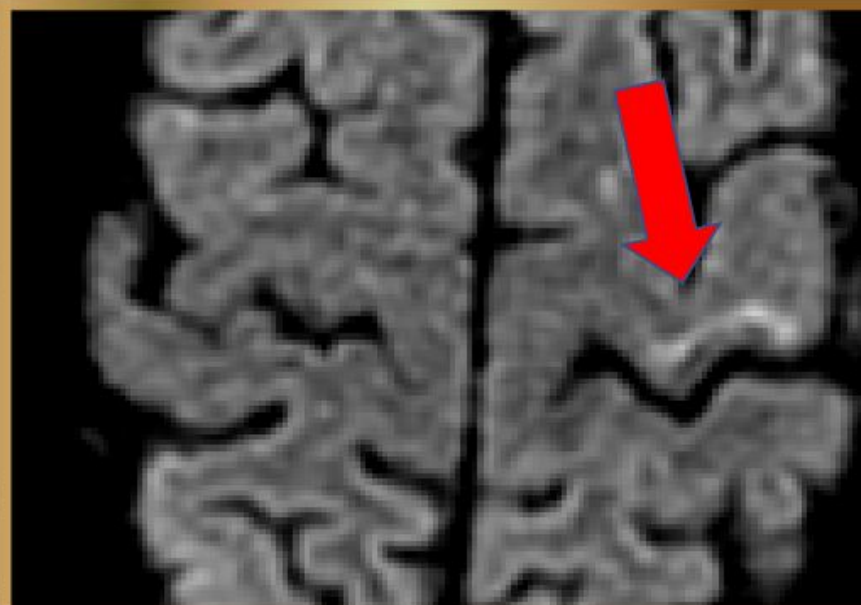

DIFERENCIAL HIPERINTENSIDADE DE SINAL SUBCORTICAL DOS GIROS PRÉ CENTRAIS



Encefalopatia hepática aguda



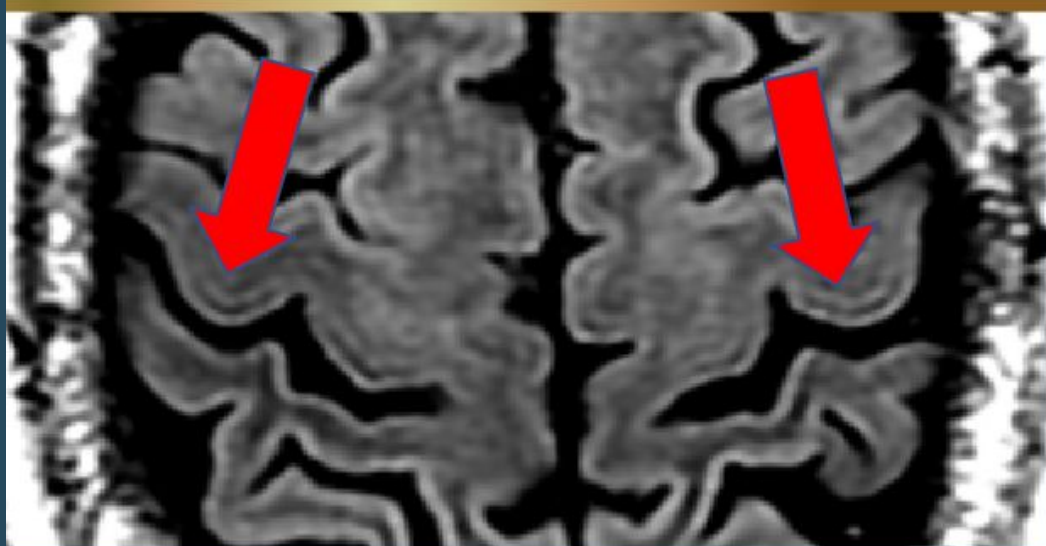

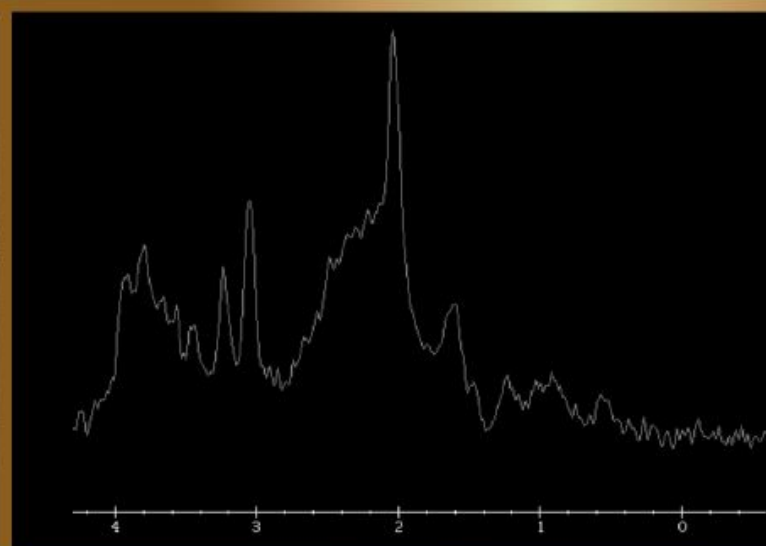

LEMP





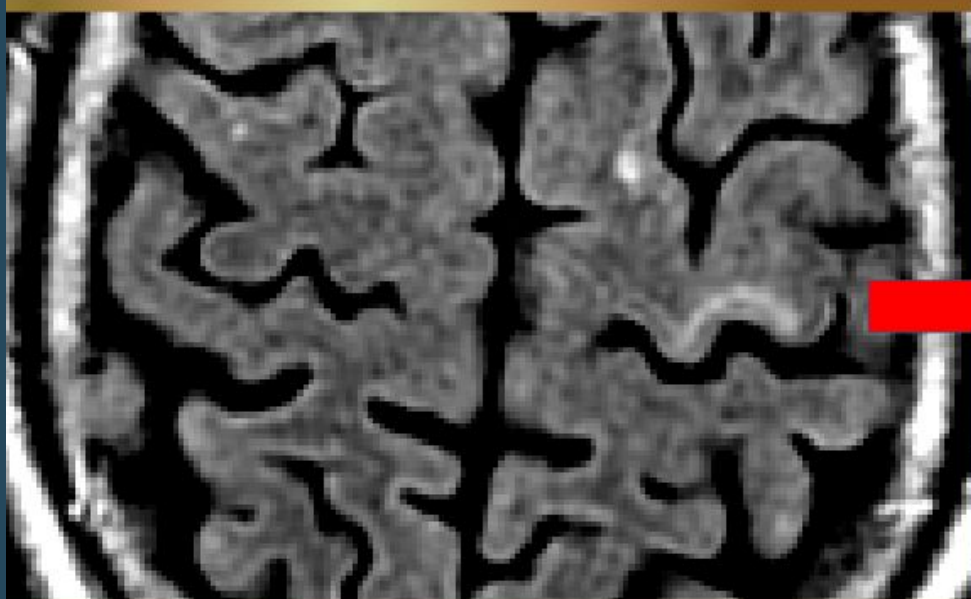

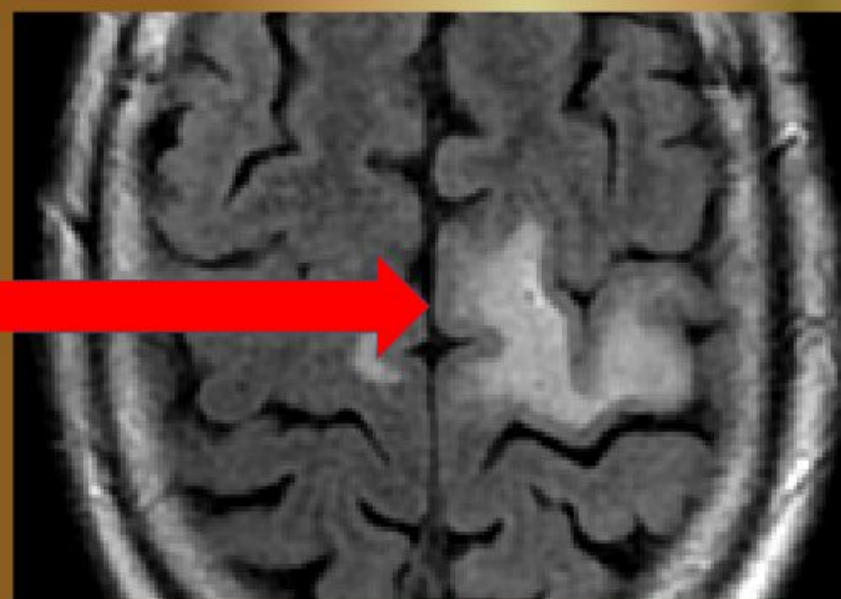

NEUROsky

EDUCAÇÃO CONTINUADA ESPECIALIZADA

www.neurosky.med.br

Neurorradiologia

Seja um NEUROskyer!

#Siga #Curta #Participe #Capacite #Compartilhe

  @neurosky.med

  @neurosky.med

  @neurosky_med